International Seminars in Surgical Oncology



Case report

Open Access

Pagets disease of uncertain origin: case report

Ashok Subramanian*¹, Hilary Birch², Rita McAvinchey³ and Adam Stacey-Clear¹

Address: ¹Department of General Surgery, East Surrey Hospital, Canada Avenue, Redhill, Surrey, UK, ²Department of Histopathology, East Surrey Hospital, Canada Avenue, Redhill, Surrey, UK and ³Department of Radiology, East Surrey Hospital, Canada Avenue, Redhill, Surrey, UK

Email: Ashok Subramanian* - ashsubramanian@hotmail.com; Hilary Birch - Hilary.Birch@sash.nhs.uk; Rita McAvinchey - Rita.McAvinchey@sash.nhs.uk; Adam Stacey-Clear - Adam.Stacey.Clear@sash.nhs.uk

* Corresponding author

Published: 6 May 2007

International Seminars in Surgical Oncology 2007, 4:12 doi:10.1186/1477-7800-4-12

This article is available from: http://www.issoonline.com/content/4/1/12

© 2007 Subramanian et al; licensee BioMed Central Ltd.

This is an Open Access article distributed under the terms of the Creative Commons Attribution License (http://creativecommons.org/licenses/by/2.0), which permits unrestricted use, distribution, and reproduction in any medium, provided the original work is properly cited.

Abstract

Background: Pagets disease of the nipple presents as an eczematous lesion, occurs in I-4% of all female breast carcinoma cases and is invariably associated with underlying malignancy either overt or occult. The majority of these cases are invasive disease although 40–45% are associated with DCIS.

Case presentation: A 39 year old lady presented to our unit with a palpable lump in the right breast. Radiological and histological investigation proved this to be an extensive area of Ductal Carcinoma in Situ (DCIS) for which she underwent a simple mastectomy and immediate latissimus dorsi flap reconstruction. Histology revealed high grade DCIS with 2 small foci of invasive carcinoma. At I year the patient represented with a nodule adjacent to the reconstruction scar which was proved on biopsy to be consistent with Paget's disease. This was proved on formal excision.

Conclusion: In the absence of underlying breast or apocrine tissue this case details a case of Paget's disease of uncertain origin.

Background

Pagets disease of the nipple accounts for between 1–4% of all cases of female breast carcinoma and presents as a chronic eczematous change of the nipple often with an underlying palpable lump. Classically the underlying carcinoma is invasive in nature although in 40–45% of cases the underlying pathology is DCIS. A prerequisite to the development of this condition is the presence of the nipple or at least underlying mammary tissue both of which were absent in this case. We present a case of a 39 year old lady who re-presented with Pagets disease following mastectomy and latissimus dorsi reconstruction, in the absence of a nipple or underlying breast tissue.

Case presentation

Received: 15 February 2007 Accepted: 6 May 2007

A 39 year old lady was referred to our breast unit with a one week history of a lump in the lateral aspect of the right breast. On examination, a generalized hardness was felt in the right breast together with central retraction of the nipple.

Mammography revealed malignant microcalcification affecting the whole breast with core biopsy proving high grade ductal carcinoma in situ (DCIS).

Following discussion at the multi disciplinary meeting, she underwent a mastectomy and axillary sampling

together with an immediate latissimus dorsi (LD) reconstruction flap. Post-operative recovery was unremarkable and the cosmetic result was good.

Histology of the breast revealed 120 mm of high grade DCIS of mixed comedo and solid type. Two separate foci of invasive ductal carcinoma (Grade 1 and Grade 2) were identified. The margins were clear of tumour by 1.3 mm (in-situ disease) and 5.8 mm (invasive component). No evidence of Paget's disease was documented at this time. The axillary sample was negative for tumour.

As the tumour demonstrated strong Estrogen/Progesterone positivity, Mrs K.S was started on postoperative Tamoxifen treatment but this was discontinued within 6 months due to adverse side effects. On her second postoperative visit, a small erythematous skin lesion was noted on the superio-medial aspect of the flap adjacent to the scar (Fig 1).

A punch biopsy was obtained which revealed foci of atypical cells within the epidermis with Pagetoid spread. Immunostaining showed positivity for CAM 5.2, CEA and EMA, consistent with. Paget's disease.

A wide local excision of the lesion was performed and the specimen was sent for a histological second opinion. This showed acanthosis, hyperkeratosis with focal parakeratosis and extensive replacement of the epidermis by pleomorphic epithelial cells with marked pagetoid pattern (Fig 2). Tumour cells extended into adjacent hair follicles and immunohistochemistry confirmed features of Paget's disease.

The differential diagnosis was between that of Paget's disease of the breast (although there was no underlying breast tissue or nipple and it was not seen in the original

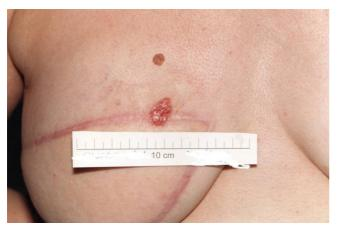

Figure I
Recurrent nodule in the latissimus dorsi reconstruction scar.

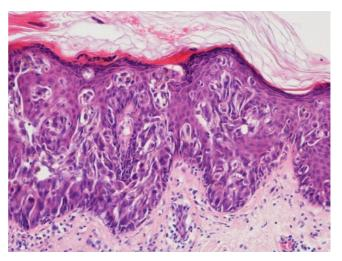

Figure 2 Histological section of skin showing malignant glandular epithelial cells within the epidermis (Paget's disease) H&E ×200.

mastectomy specimen) and extra-mammary Paget's disease of the skin.

Because of the past history of breast carcinoma, a diagnosis of Paget's disease of the breast was made.

Conclusion

Paget's disease of the breast was first described by Sir James Paget in 1874 [1] who described "an eczematous change in the skin of the nipple preceding an underlying mammary cancer". It occurs in 1 – 4% of all female breast carcinoma cases and is invariably associated with underlying malignancy either overt or occult. The majority of these cases are invasive disease although 40–45% are associated with DCIS [2].

Opinion is divided regarding the pathogenesis of this condition.

It is thought that malignant epithelial cells from intraductal carcinoma, extend into the overlying epidermis through mammary duct epithelium and proliferate in the epidermis causing thickening of the nipple and areolar skin. This is supported by the observation that Paget cells often share cell surface markers with the underlying breast carcinoma (e.g CAM 5.2, CEA, c-erb 2 and EMA) [3,4]. Normal epidermal keratinocytes produce and release the mobility factor heregulin-alpha which is chemotactic for heregulin receptors (Her-2) and coreceptors Her 3 and Her 4 which are produced by Pagets cells. This is thought to result in migration of these cells to the nipple epidermis [5].

Others believe that Paget's cells are derived from clear nipple epithelium (Toker) cells [6] and that underlying intraductal carcinoma is simply coexisting with this disease [7].

Extramammary Paget's disease was first described by Radcliffe Crocker in 1889. It is histologically identical but anatomically different to mammary Paget's disease affecting sites rich in apocrine glands such as the genetalia, axillae, perineum, and external auditory canal [8,9]. Unlike mammary Paget's disease, the majority (75%) of cases arise de-novo as a primary cutaneous adenocarcinoma with the epidermis being infiltrated by neoplastic cells showing glandular differentiation. In the remaining 25% there is an associated underlying in-situ or invasive carcinoma, most commonly a primary adnexal apocrine carcinoma which produces the skin lesion as a secondary event [10].

In our case, following mastectomy and latissimus dorsi reconstruction, a focus of Paget's disease was found in the scar bridging the breast and transplanted skin. Neither of these areas are apocrine rich and therefore would be unlikely candidates for extramammary Paget's disease. In the absence of a a nipple, underlying ductal epithelium or breast tissue in general it is also very hard to explain as part of mammary Paget's disease.

In this case, neoplastic cells from an axillary apocrine carcinoma may have migrated up the hair follicle and along the surgical scar but the exact pathogenesis still remains unclear.

References

- Paget J: On diseases of the mammary areola preceding cancer of the mammary gland. St Bartholomew Hospital Reports, London 1874, 10:87-89.
- Kothari K, Beechey-Newman N, Hamed H, Fentiman I, D'Arrigo C, Hanby AM, Ryder K: Paget disease of the nipple: a multifocal manifestation of higher-risk disease. Cancer 2002, 95(1):1-7.
- Meissner K, Riviere A, Haupt G, Loning T: Study of neu-protein expression in mammary Paget's disease with and without an underlying breast carcinoma and in extramammary Paget's disease. American Journal of Pathology 1990, 137(6):1305-9.
- 4. Valdes EK, Feldman SM: Pagets disease of the breast. The Breast Journal 2006, 12(1):83.
- Schelfhout VR, Coene ED, Delaey B, Thys S, Page DL, De Potter DR: Pathogenesis of Paget's disease: epidermal heregulin-alpha, motility factor, and the HER receptor family. J Natl Cancer Inst 2000, 92(8):622-8.
- Lundquist K, Kohler S, Rouse RV: Intraepidermal cytokeratin 7
 expression is not restricted to Paget cells but is also seen in
 Toker cells and Merkel cells. Am J Sur Path 1999, 23(2):219-9.
- Morrandi L, Pession A, Marucci GI, Foschini MP, Pruneri G, Viale G, Eusebi V: Intraepidermal cells of Paget's carcinoma of the breast can be genetically different from those of the underlying carcinoma. Human Pathology 2003, 34(12):1321-30.
- Jaworsky C, Miller SJ, Maloney ME: Extramammary Paget's disease. Cutaneous Oncology: Pathophysiology, diagnosis and management 1998:789-795.
- Lloyd J, Flanagan AM: Mammary and extramammary Paget's disease. Journal of clinical pathology 2000, 53(10):742-9.

 Chandra JJ: Extramammary Paget's disease: prognosis and relationship to internal malignancy. J Am Acad Dermatolo 1985, 13(6):1009-14.

Publish with **Bio Med Central** and every scientist can read your work free of charge

"BioMed Central will be the most significant development for disseminating the results of biomedical research in our lifetime."

Sir Paul Nurse, Cancer Research UK

Your research papers will be:

- \bullet available free of charge to the entire biomedical community
- peer reviewed and published immediately upon acceptance
- cited in PubMed and archived on PubMed Central
- yours you keep the copyright

Submit your manuscript here: http://www.biomedcentral.com/info/publishing_adv.asp

